Zahra Kashi (MD)^{1, 2, 3} Zhila Torabizadeh (MD)⁴ Ozra Akha (MD)^{*1} Ali Yaseri (MD)⁴ Mohammad Hosein Shahidi (MD)⁴ Marjan Mokhtare¹

1- Department of Internal Medicine, Imam Khomeini Hospital, Mazandaran University of Medical Sciences, Sari, Iran. 2- Traditional and **Complementary Medicine** Research Center, Mazandaran University of Medical Sciences, Sari, Iran. 3- Infertility and reproductive Health Research Center, Babol University of Medical Sciences, Babol, Iran. 4- Department of Pathology, Imam Khomeini Hospital, Mazandaran University of Medical Sciences, Sari, Iran.

* Correspondence:

Ozra Akha, Department of Internal Medicine, Imam Khomeini Hospital, Razi Street, Mazandaran University of Medical Sciences, Sari, Iran.

E-mail: zr_akha@yahoo.com Tel: 0098 151 2261701-4 Fax: 0098 151 2264044

Received: 12 Jun 2011 **Revised:** 15 Aug 2011 **Accepted:** 26 Sep 2011

Combination of aspiration and non-aspiration fine needle biopsy for cytological diagnosis of thyroid nodules

Abstract

Background: Good cytological sample is very important for the cytological diagnosis of thyroid nodules. The aim of this study was to evaluate the adequacy of prepared samples by the combination of aspiration and non- aspiration fine needle biopsy.

Methods: In this descriptive – analytical study, sampling was done simultaneously for each patient in fine needle aspiration and non-aspiration biopsy. The sufficiency of samples was studied using Mair Scoring System. Wilcoxon Signed Rank test was used for the data analysis.

Results: Three hundred two cases (289 females, 13 males) with the mean age of 43.83 ± 12.9 years were evaluated. Inadequate samples were 31 (10.3%) in fine needle aspiration, 40 (13.2%) in non-aspiration and 13 cases (4.3%) by using two methods together (p=0.0001). The average total score was 6.00 ± 2.17 in fine needle aspiration and 5.76 ± 2.26 in non-aspiration method (p=0.08), and 6.6 ± 1.98 in the combination of the two methods (p<0001 comparing with one method alone).

Conclusion: The results show that using both methods simultaneously in each nodule considerably increases the efficiency of samples for cytological diagnosis.

Key words: Fine needle aspiration, Fine- needle- non-aspiration, Thyroid nodule, fine needle biopsy, Technique, Cytology.

Caspian J Intern Med 2011; 2(4): 299-303

Thyroid nodules are very common clinical findings worldwide. The estimated range of prevalence of thyroid nodules based on palpation in North America was from 4% to 7% (1, 2). In Iran, the prevalence of thyroid nodules was reported to be 3% of men and 8.3% of women and overall 5.9% of the Iranian population had thyroid nodules (3). These nodules are frequently observed in endemic goiter areas, to 2.5 times more (4-6). The clinical importance of thyroid nodules is primarily the need to exclude the presence of a thyroid malignant lesion, which accounts for about 1% to 10% of all thyroid nodules (7-9). Furthermore, epidemiologic studies indicated that the rate of thyroid cancer is on the rise (10, 11). Fine needle aspiration (FNA) is the first diagnostic method in the assessment of thyroid nodules cytology (12-14).

In different studies, this method has had 65-98% sensitivity and 72-100% specificity (15). FNA is a simple, accurate and cost-effective test that is routinely used as the first step in the evaluation of thyroid nodules, especially in thyroid disease groups that need curable surgical treatment (16).

This method has the same reliability in all age groups (17). Naturally, the adequacy of specimens is very important in accurate pathologic results (18). The quantitative and qualitative adequacy of samples significantly depends on several factors, such as the skill of physicians in FNA performance and the size of needles. Inserting a needle into vascular organs, such as the thyroid gland, however, leads to microscopic intraparanchymal hemorrhages.

In aspiration method, the tissue is actively aspirated into the needle, which can result in diluted cell content and disrupted architecture of tissue. Tissue damage and hemorrhage are two important factors that affect sample adequacy (19). To overcome these problems, Briffod et al. introduced the non- aspiration technique in breast and liver masses in 1982 (19). Then, the non-aspiration technique was firstly applied by Santos in 1988 to obtain cytological specimens from thyroid nodules (20).

Fine needle non-aspiration (FNNA) avoids aspiration and depends on capillary effect of the needle (19). There are some studies about the usefulness of FNNA method for sampling of eye, liver, breast and thyroid masses (21-25). Several subsequent studies have reported conflicting results between FNA and FNNA (26-32). Some studies have reported that FNNA produces better specimens for cytological diagnosis (26, 27). Other reports claim equivalence of the two methods (28). Moreover, previous studies had some limitations.

Small population of study, different groups of thyroid disorders for sampling such as diffuse and nodular lesions, sampling from multiple different organs, evaluation of only nodules with 1-4 cm diameter, induced iatrogenic trauma before sampling are some of the limitations of these studies (26-31).

According to the defects and conflicts in previous findings, this study was designed to evaluate the adequacy of prepared samples in the combination of aspiration and non aspiration fine needle biopsy of thyroid nodules.

Methods

This descriptive – analytical study was done on patients with thyroid nodule referred to Endocrine clinics in Sari, Iran, from 2006 to 2008. The Research and Ethics Committee of Mazandaran University of Medical Sciences approved this research project. The aim of the study was explained to the patients and the written consent were obtained by all of them. The excluding criteria were history of bleeding disorders and the use of anticoagulant drugs.

FNA and FNNA methods were applied to all the patients by a single skilled endocrinologist. FNA followed by FNNA were performed in half of the studied patients and vice versa. This was done because of the damage and hemorrhage caused by the first procedure as well to minimize the differences in results induced by the first procedure. FNA was performed with a 25-gauge needle attached to 10-ml disposable plastic syringe. The syringe pump was aspirated with 5cc thyroid material for 5-10s repetitively moving with a vertically positioned needle.

FNNA technique was performed as follows: The hub of a 25- gauge needle was held in a pencil – grip position, and the needle was gently inserted into the nodule after 5-10 secs of repetitive motions back and forth. When the material flowed into the needle through capillary action and appeared in the hub, the needle was withdrawn and attached to the syringe with air inside. Then, the plunger was used to expel the material into glass slides. Sampling was repeated two times for small nodule (size <2 cm) and three times for larger nodules (size >2 cm) by each method.

In cases of cystic lesion, the entire material was aspirated and then the residual nodule was sampled by both techniques. Although the aspirated fluid was sent to cytocentrifuge, the contribution of these smears was not included in the first interpretation. For patients with multiple nodules, the dominant nodule was sampled.

Smears were stained by Giemsa and Papanicolaou method. In Papanicolaou staining method, we used 95% ethanol for the immediate fixation of samples. The smears were sent to a well-experienced cytopathologist on blind condition who scored the samples according to Mair criteria presented in table 1. A cumulative score between 0 and 10 was allocated to each fine needle specimen, which was then assigned to one of the three categories based on the total points scored (28).

Table 1. Mair scoring system for cytopathologic diagnosis

0=inadequate for diagnosis, 1=adequate for diagnosis 2= easy for diagnosis

Background blood or clot (0-2)

Amount of cellular material (0-2)

Degree of cellular degeneration (0-2) Degree of cellular trauma (0-2) Retention of appropriate architecture (0-2) Total score: (0-2) inadequate for cytopathologic diagnosis, (3-6) adequate for cytopathologic diagnosis, (7-10) excellent for cytopathologic diagnosis The gender, age, size of nodule, number of nodules (single or multiple) and nodular consistency were recorded. Each parameter of score was done separately and also the total score was compared between the two techniques and their combination. SPSS software version 17.0 was used for the data analysis. To compare the scores of the two techniques Wilcoxon signed ranks test was used. A pvalue less than 0.05 was considered significant.

Results

Three hundred two patients, 289 Females (95.7%) and 13 males (4.3%) were enrolled in the study. Their mean age was 43.83 ± 12.9 years. Seven (2.3%) samples were papillary carcinoma. figure 1 shows the overall cytopathological report of specimens. One hundred forty-seven patients (48.7%) had single nodule; the others (51.3%) had multiple nodules. Fourteen patients (4.6%) had soft consistency, 261 patients (86.4%) had firm consistency, and 27 patients had hard consistency in examination the cases varies with regard to nodular size. 4 cases (1.3%) <1cm, 235 cases (77.8%) between 1 and 4 cms, 63 cases (20.9%) >4cms.

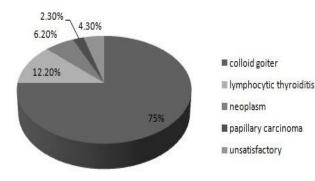

Figure 1. Distribution of thyroid pathology in 302 cases with thyroid nodule

The review of cytological report showed that in FNA method, 31 (10.3%) and in FNNA method 40 (13.2%), totally the samples were inadequate for diagnosis (p<0.01). With both methods together, 13 samples (4.3%) were non-diagnostic and this difference was statistically significant in comparison to a single method (FNA or FNNA) (p=0.0001) (table 2). The average total score was 6.00 ± 2.17 in fine needle aspiration and 5.76 ± 2.26 in fine needle non-aspiration (p=0.08) and 6.6 ± 1.98 in the combination of two methods (p<0.0001). Background blood in FNA method and the

amount of cellular material and retention of appropriate architecture were better in FNNA method (table 3).

The adequacy of samples was not associated with nodular size. Papillary carcinoma was reported in 1.6% of samples with nodular size ≥ 4 cms and 2.5% of samples with nodular size less than four centimeters (p=0.8). More than eighteen percent of hard nodules, 0.8% of firm nodules and none of soft nodules were malignant (p<0.001). We found malignancy in 0.6% of samples with multinodular goiter and 4.1% of samples with single nodule (p=0.05).

Table 2. Frequency of unsatisfactory specimens for FNA,FNNA and combination of both methods

Adequacy of specimens	FNA N (%)	FNNA N (%)	FNA+FNNA N (%)
Unsatisfactory	31 (10.3)	40 (13.2)¶	13 (4.3)*
Adequate for diagnosis	149 (49.3)	164 (54.3)	135 (44.7)
Excellent for diagnosis	122 (40.4)	98 (32.5)	154 (51)

*pvalue<0.01(FNA+FNNA vs FNA or FNNA) and pvalue<0.0001 (FNA vs FNNA)

 Table 3. Comparison of FNA and FNNA techniques by

 each assessment Parameter

Techniques	FNA	FNNA	P. value
Parameter	Mean±SD	Mean±SD	
Background blood	1.82 ± 0.42	1.87±0.36	0.01
Amount of cellular material	1.28 ± 0.65	1.19±0.65	0.04
Degree of cellular degeneration	0.99 ± 0.57	0.93 ± 0.62	0.1
Degree of cellular trauma	0.98 ± 0.58	0.93 ± 0.62	0.1
Retention of appropriate architecture	0.97±1.03	0.83±0.61	0.02
Total score	6.00 ± 2.17	5.76±2.3	0.08

Discussion

One of the most important problems in cytopathologic study and diagnosis in thyroid nodule is the preparation of a suitable sample. The preparation of a specimen with adequate cellularity and suitable architecture without hemorrhage and degradation is very significant (9). The biopsy without aspiration (FNNA) has been introduced as the easier technique than FNA (33).

In this study, the combination of FNA and FNNA were significantly better than one method alone. We found that in FNA method the amount of cellular material is higher and appropriate architecture is retained more, but the background blood is higher than FNNA method. This difference can be the cause of better adequacy of samples by the combination of two methods compared to one method alone. Kamal and Haddadi-Nezhad reported similar adequacy for the two techniques in their patients and they believed that the use of both techniques considerably decreased the number of unsatisfactory specimens but since their population study was smaller than our study, they could not find the cause of their findings (30, 31).

Pothier in 2006 in a systematic review could not find any superiority of one method, but they did not discuss about the combination of the two methods (34). Gosh et al. studied about 160 superficial and deep nodules in breast, thyroid, lymph node and liver. They reported some advantages and disadvantages for each method and believed that by the combination of the two techniques, a better diagnostic accuracy can be achieved. The number of thyroid samples in their study was low (14 cases) (35). In Romitelli study, thyroid nodule FNNA sampling from 104 patients had better quality and fewer inadequate results. They did not have suggestions about the combination of the two methods and the number of cases in their study was low (26).

Haddadi-Nezhad et al. reported no differences between FNNA and FNA for each item. One of the conflicting problems in this study was iatrogenic traumatization before thyroid sampling and small population (31). One of the advantages of our study is the existence of more samples for comparison. In our study, the prevalence of malignancy was more in nodules with more than 4 cms. in diameter and hard consistency. In addition, malignancy was higher in patients with single nodule, although some patients with multinodular goiter had malignancy, too. The limitation of our study was that, we did not use the guided sonography biopsy for all the samplings, but we did the biopsy with the guided sonography for small nodules and some multinodular goiter.

In conclusion, in this study we did not find significant differences between FNA and FNNA methods in total score, but field hemorrhage was better in FNNA method, whereas, the amount of cellular material and retention of appropriate architecture were better in FNA method. This can be a reason of preference of using the combination of two methods than one method alone. We suggest the combination of both sampling techniques FNA and FNNA for each thyroid nodule.

Caspian J Intern Med 2(4): Autumn 2011 Kashi Z, et al.

Acknowledgments

The authors are grateful to Mazandaran University of Medical Sciences for the acceptance and grant of this study and to Dr. Reza Ali Mohammadpoor for the data analysis.

References

- Vander JB, Gaston EA, Dawber TR. The significance of nontoxic thyroid nodules. Final report of a 15-year study of the incidence of thyroid malignancy. Ann Intern Med 1968; 69: 537-40.
- Rojeski MT, Gharib H. Nodular thyroid disease. Evaluation and management. N Engl J Med 1985; 313: 428-36.
- Heydarian P, Azizi F. Thyroid dysfunction and autoantibodies 10 years after implementation of universal salt iodization: Tehran Thyroid Study. Iranian J Endocrinal Metabol 2002; 4: 229-41. [In Persion]
- 4. Dean DS, Gharib H. Epidemiology of thyroid nodules. Best Pract Res Clin Endocrinol Metab. 2008; 22: 901-11.
- 5. Knudsen N, Laurberg P, Perrild H, et al. Risk factors for goiter and thyroid nodules. Thyroid 2002; 12: 879-88.
- 6. Gharib H, Goellner JR. Fine-needle aspiration biopsy of thyroid nodules. Endocr Pract 1995; 1: 410-7.
- Belfiore A, Giuffrida D, La Rosa GL, et al. High frequency of cancer in cold thyroid nodules occurring at young age. Acta Endocrinol (Copenh) 1989; 121: 197-202.
- Larijani B, Aghakhani S, khajeh-Dini H, Baradar-Jalili R. Clinico-pathological features of thyroid cancer as observed in five referral hospitals in Iran-a review of 1177 cases. Acta Oncol 2003; 42: 334-7.
- Gharib H. Fine –needle aspiration biopsy of thyroid nodules: advantages, limitations, and effect. Mayo Clin Proc 1994; 69: 44-9.
- Deandrea M, Gallone G, Veglio M, et al. Thyroid cancer histotype changes as observed in a major general hospital in a 21-year period. J Endocrinol Invest 1997; 20: 52-8.
- Reynolds P, Elkin EP, Layefsky ME, Lee GM. Cancer in California school employees, 1988-1992. Am J Ind Med 1999; 36: 271-8.
- Castro MR, Gharib H. Thyroid Fine-needle aspiration biopsy: progress, practice, and pitfalls. Endocr Pract 2003; 9: 128-36.

- Kini U, Buch A, Bantwal G. Role of FNA in the medical management of minimally enlarged thyroid. Diagn Cytopathol 2006; 34: 196-200.
- 14. Basolo F, Ugolini C, Proletti A, et al. Role of frozen section associated with intraoperative cytology in comparison to FNA and FS alone in comparison to FNA and FS alone in the management of thyroid nodules. Eur J Surg Oncol 2007; 33: 769-75.
- Gharib H, Goellner J. Fine-Needle aspiration biopsy of the thyroid: an appraisal. Ann Intern Med 1993; 118: 282-9.
- 16. American Thyroid Association (ATA) Guidelines Taskforce on Thyroid Nodules and Differentiated Thyroid Cancer, Cooper DS, Doherty GM, Haugen BR, et al. Revised American Thyroid Association management guidelines for patients with thyroid nodules and differentiated thyroid cancer. Thyroid 2009; 19: 1167-214.
- 17. Arda IS, Yildirim S, Demirhan B, Firat S. needle aspiration biopsy of thyroid nodules. Arch Dis Child 2001; 85: 313-7.
- Barroeta JE, Wang H, Shiina N, et al. Is fine needle aspiration (FNA) of multiple thyroid nodules justified? Endocr Pathol 2006; 17: 61-5.
- Briffod M, Gentile A, Hebert H. Cytopuncture in the follow – up of breast carcinoma. Acta Cytol 1982; 26: 195-200.
- Santos JE, Leiman G. Nonaspiration fine needle cytology. Application of a new technique nodular thyroid disease. Acta cytol 1988; 32: 353-6.
- Zajdela A, Zillhardt P, Voillemot N. Cytological diagnosis by fine needle sampling without aspiration. Cancer 1987; 59: 1201-5.
- Raghuveer CV, Leekha I, Pai MR, Adhikari P. Fine Needle Aspiration Cytology versus Fine Needle sampling without aspiration. A prospective study of 200 cases. Indian J med Sci 2002; 56: 431-9.
- Kate MS, Kamal MM, Bobhat SK, Kher AV. Evaluation of fine needle capillary sampling in superficial and deepseated lesions. An analysis of 670 cases. Acta Cytol 1998; 42: 679-84.
- 24. Baksh S, Masih K, Singh S, Das S. Diagnostic utility of fine needle non-aspiration cytology versus fine needle

aspiration cytology in breast masses. Indian J Pathol Microbiol 2004; 47: 319-21.

- 25. Braun H, Walch C, Beham A, Moinfar F. Fine needle capillary cytology versus fine needle aspiration cytology: a comparison of quality between puncture techniques in the ENT area. Laryngorhinootologie 1997; 76: 358-63. [In German].
- Dey P, Ray R. Comparison of fine needle sampling by capillary action and fine needle aspiration. Cytopathology 1993; 4: 299-303.
- 27. Romitelli F, Di Stasio E, Santoro C, et al. A Comparative Study of Fine Needle Aspiration and Fine Non Aspiration Biopsy on suspected thyroid modules. Endocr Pathol 2009; 20: 108-13.
- Mair S, Dunbar F, Becker PJ, Du Plessis W. Fine needle cytology--is aspiration suction necessary? A study of 100 masses in various sites. Acta Cytol 1989; 33: 809-13.
- 29. Yue XH, Zheng SF. Cytologic Diagnosis by transthoracic fine needle sampling without aspiration. Acta Cytol 1989; 33: 805-8.
- Kamal MM, Arjune DG, Kulkarni HR. Comparative study of fine needle aspiration and fine needle capillary sampling of thyroid lesions. Acta Cytol 2002; 46: 30-4.
- Haddadi Nezhad S, Larijani B, Tavangar SM, Nouraei SM. Comparison of fine – needle – nonaspiration with fine – needle – aspiration technique in the cytologic studies of thyroid nodules. Endocr Pathol 2003; 14: 369-73.
- 32. Kumarasinghe MP, Sheriffdeen AH. Fine needle sampling without aspiration. Pathology 1995; 27: 330-2.
- 33. Zhu W, Michael CW. How important is on-site adequacy assessment for thyroid FNA? An evaluation of 883 cases. Diagn Cytopathol 2007; 35: 183-6.
- Pothier DD, Narula AA. Should We Apply Suction During Fine Needle Cytology of Thyroid Lesions? A Systematic Review and Meta-Analysis. Ann R Coll Surg Engl 2006; 88: 643–5.
- 35. Ghosh A, Misra RK, Sharma SP, Singh HN, Chaturvedi AK. Aspiration vs nonaspiration technique of cytodiagnosis –a crirical evaluation in 160 cases. Indian J Pathol Microbiol 2000; 43: 107-12.